

# ULCERATIVE PODODERMATITIS IN BREEDING RABBITS. IMAGES.

Joan Rosell. January 2013

[www.cunivetservice.com](http://www.cunivetservice.com)



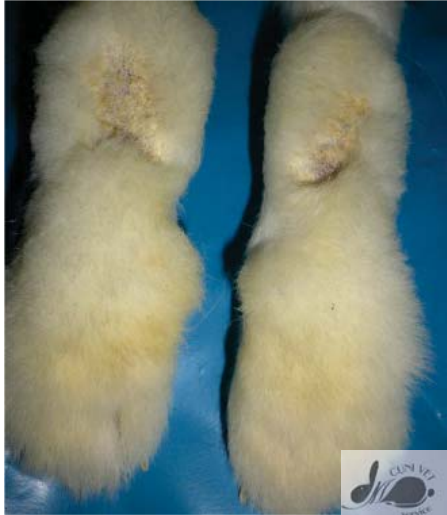

Hiperkeratosis. Callus



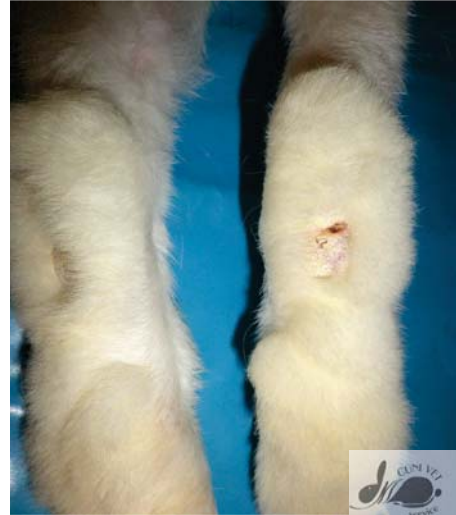

Sore Hocks. Wound. Score Grade 1



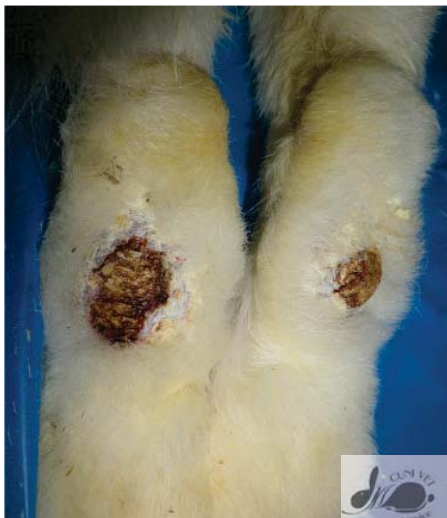

Plantar Sore Hocks. Scabs



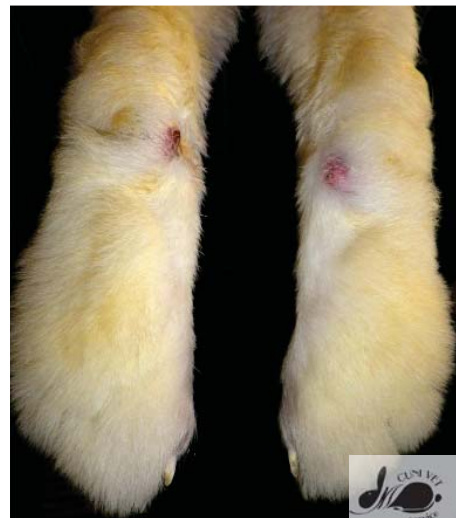

Medial Sore Hocks. Abscesses



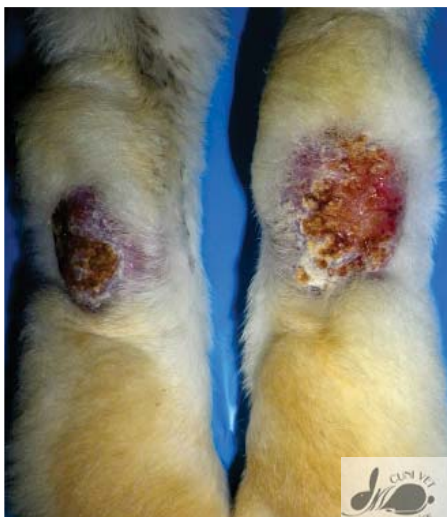

Plantar Sore Hocks. Ulcers



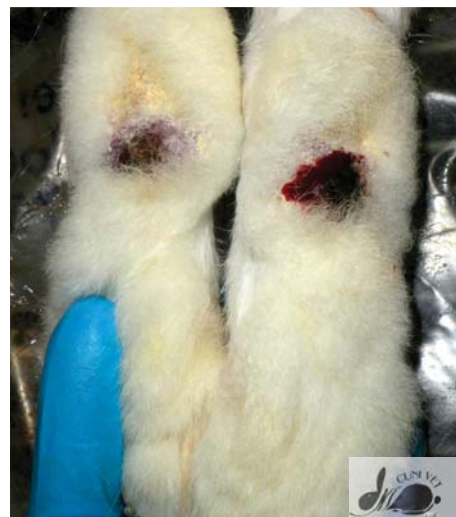

Sore Hocks. Bloody Wound